



CASO DO MÊS

SOCIEDADE BRASILEIRA DE
PATOLOGIA

Emílio Marcelo Pereira

Informes clínicos

Paciente do sexo masculino, 59 anos, com tumor do rim direito, medindo 11,5 x 10,6 cm.

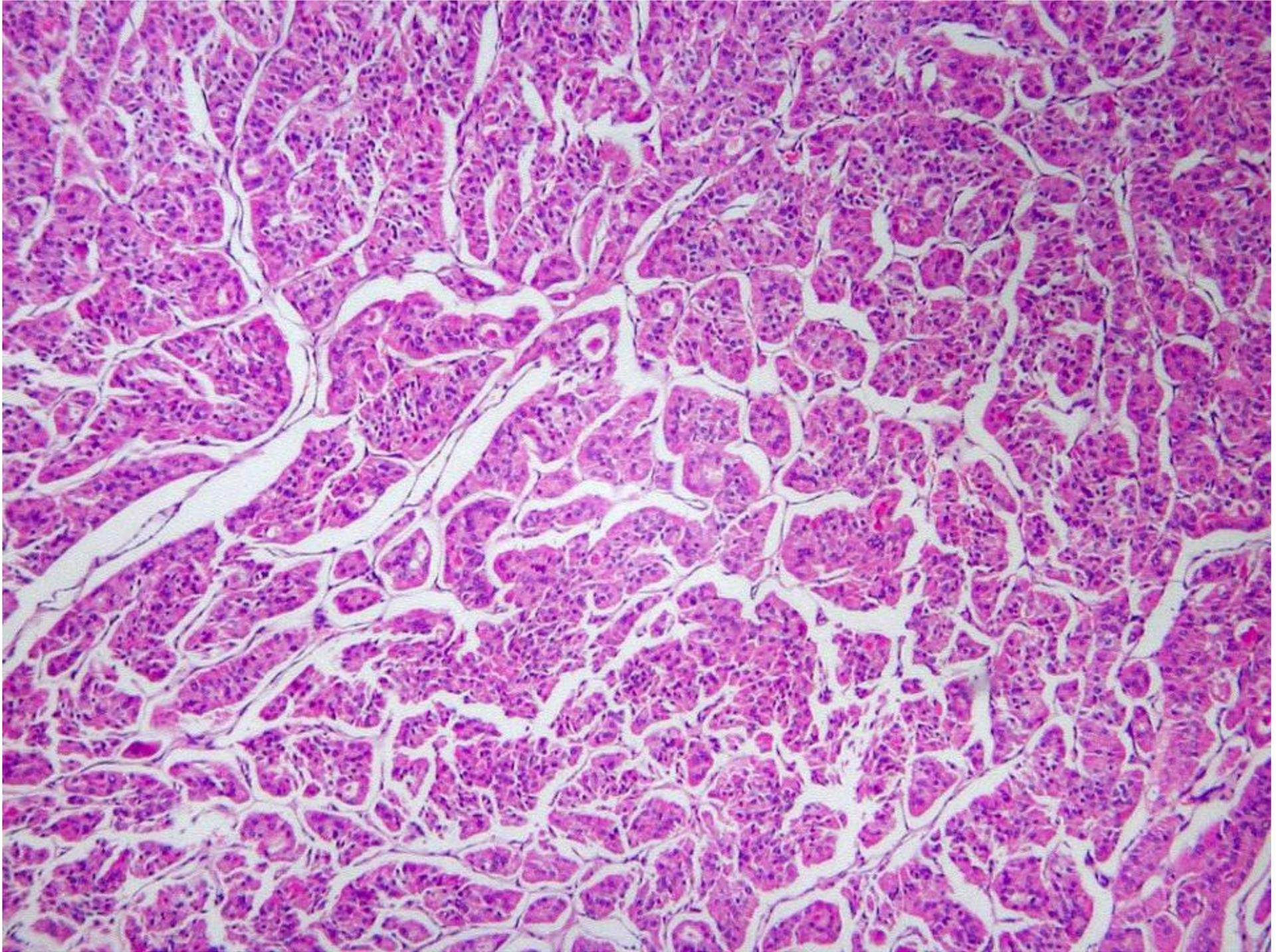

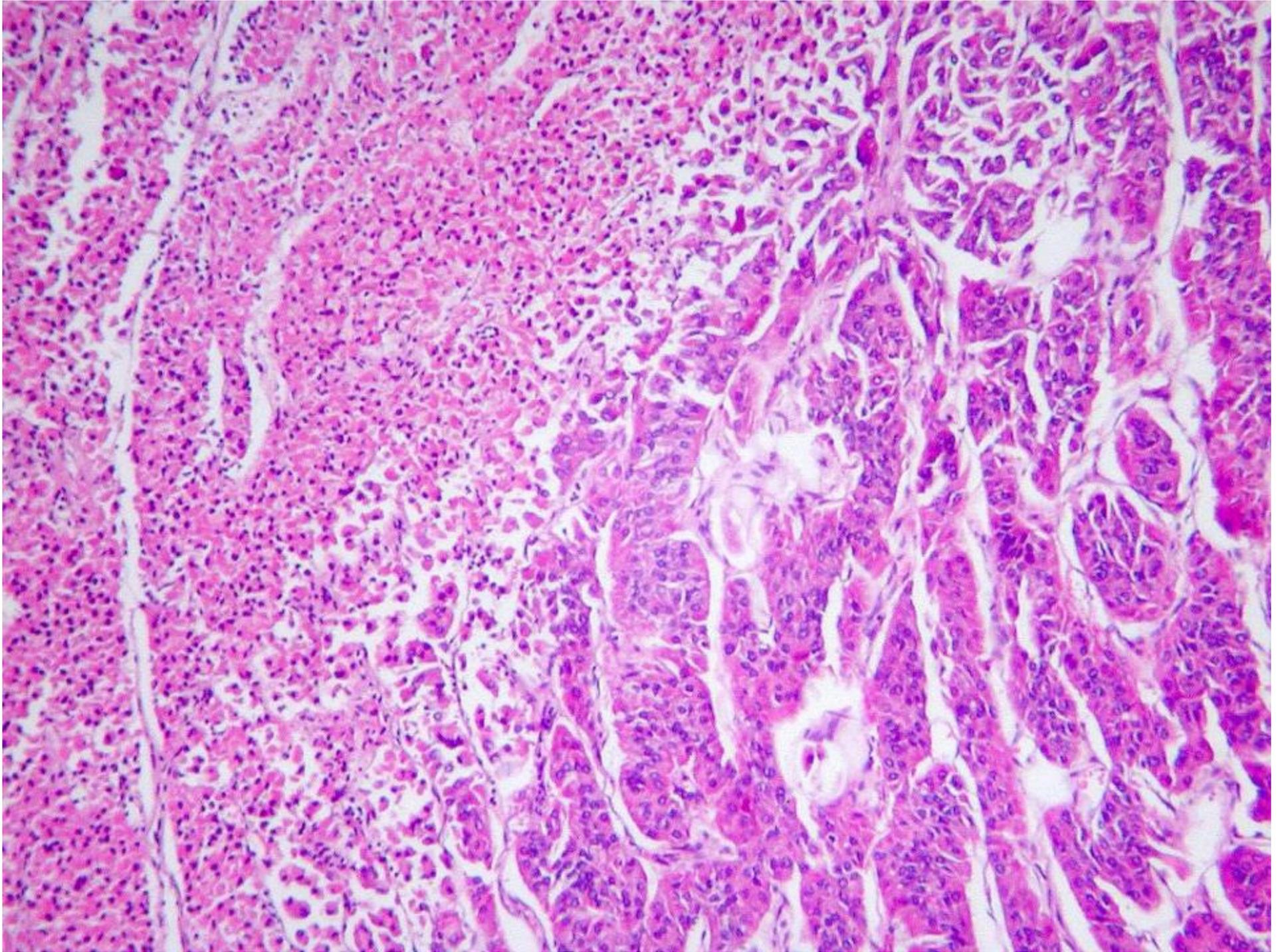

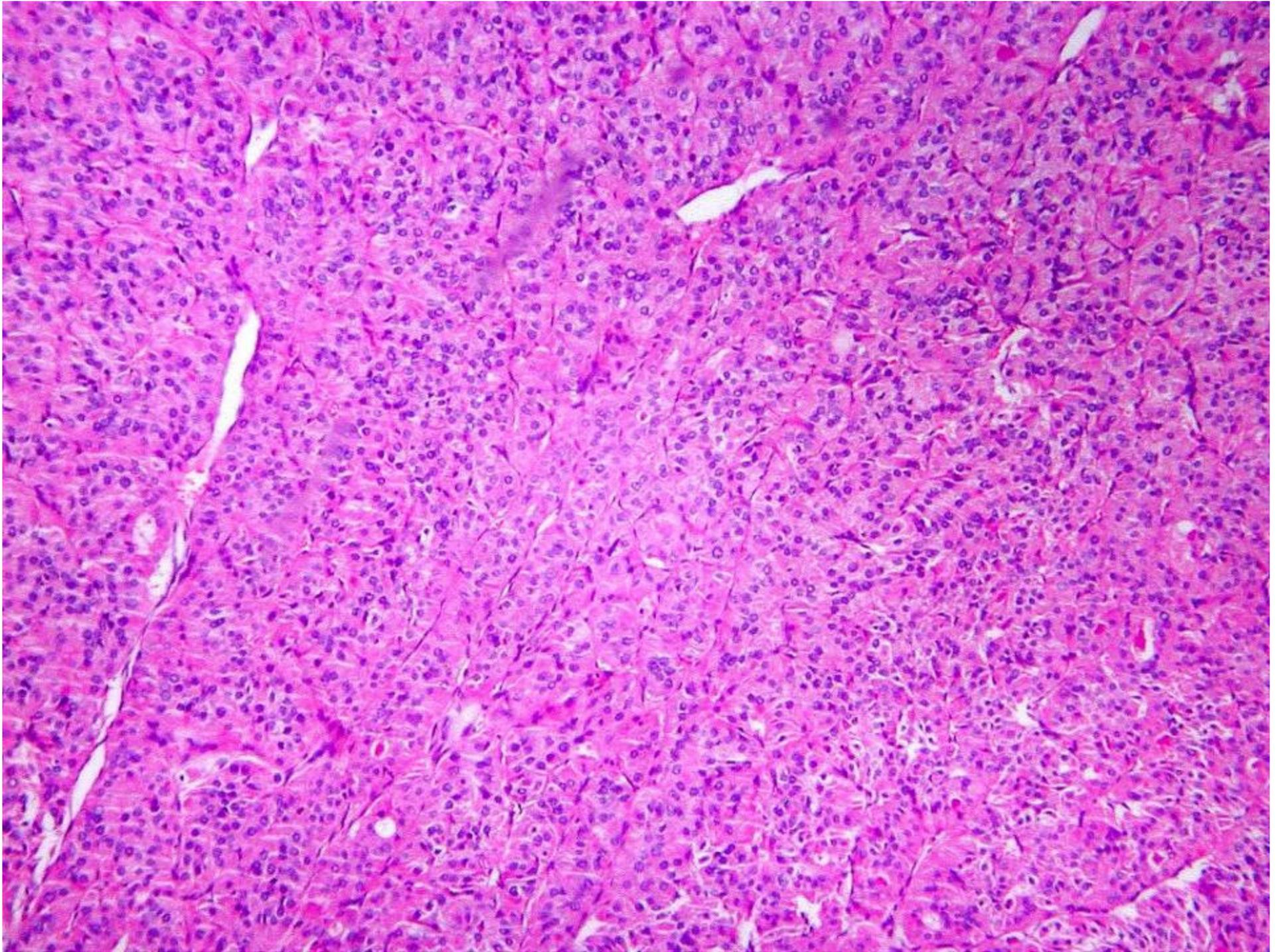

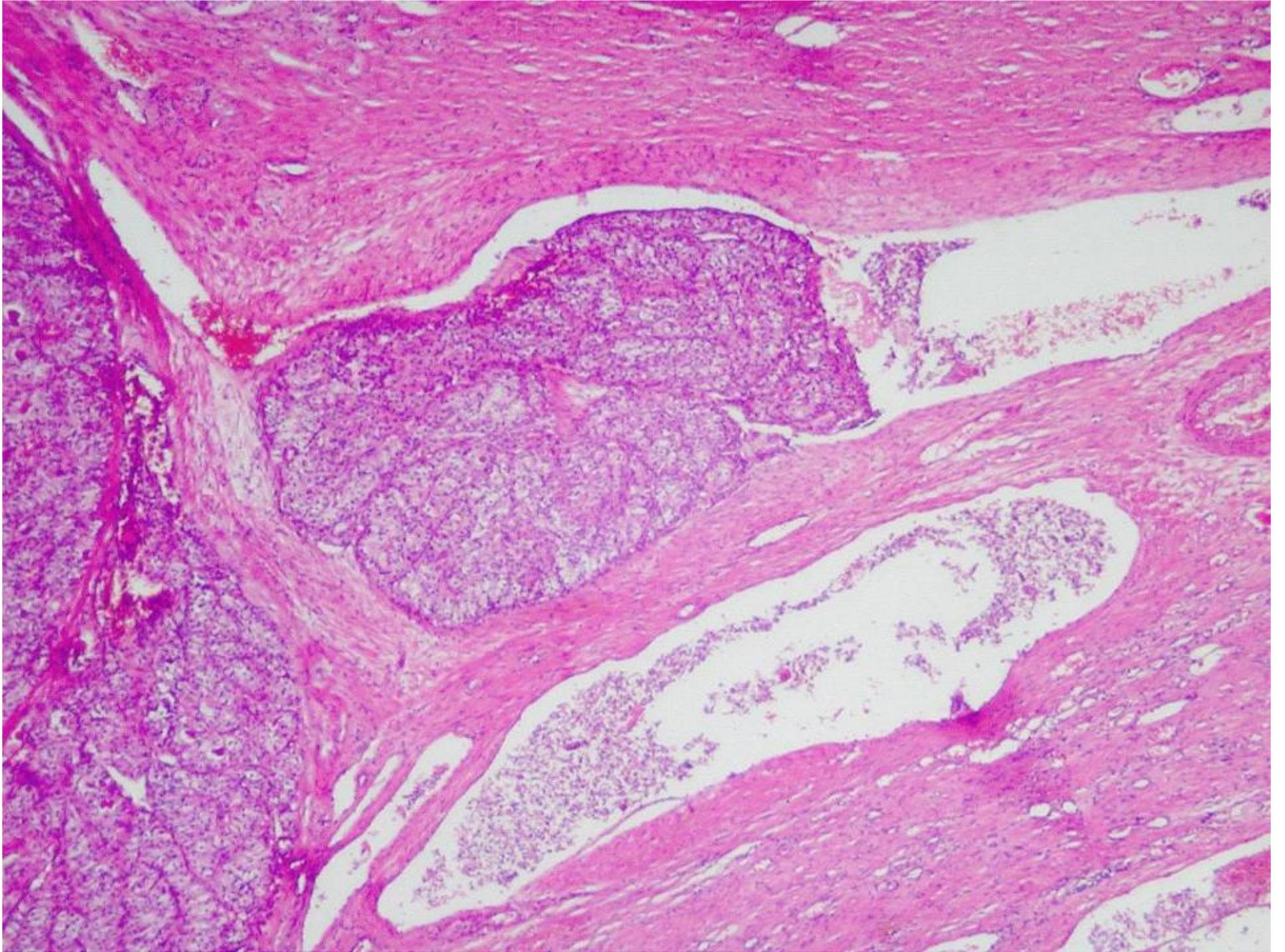

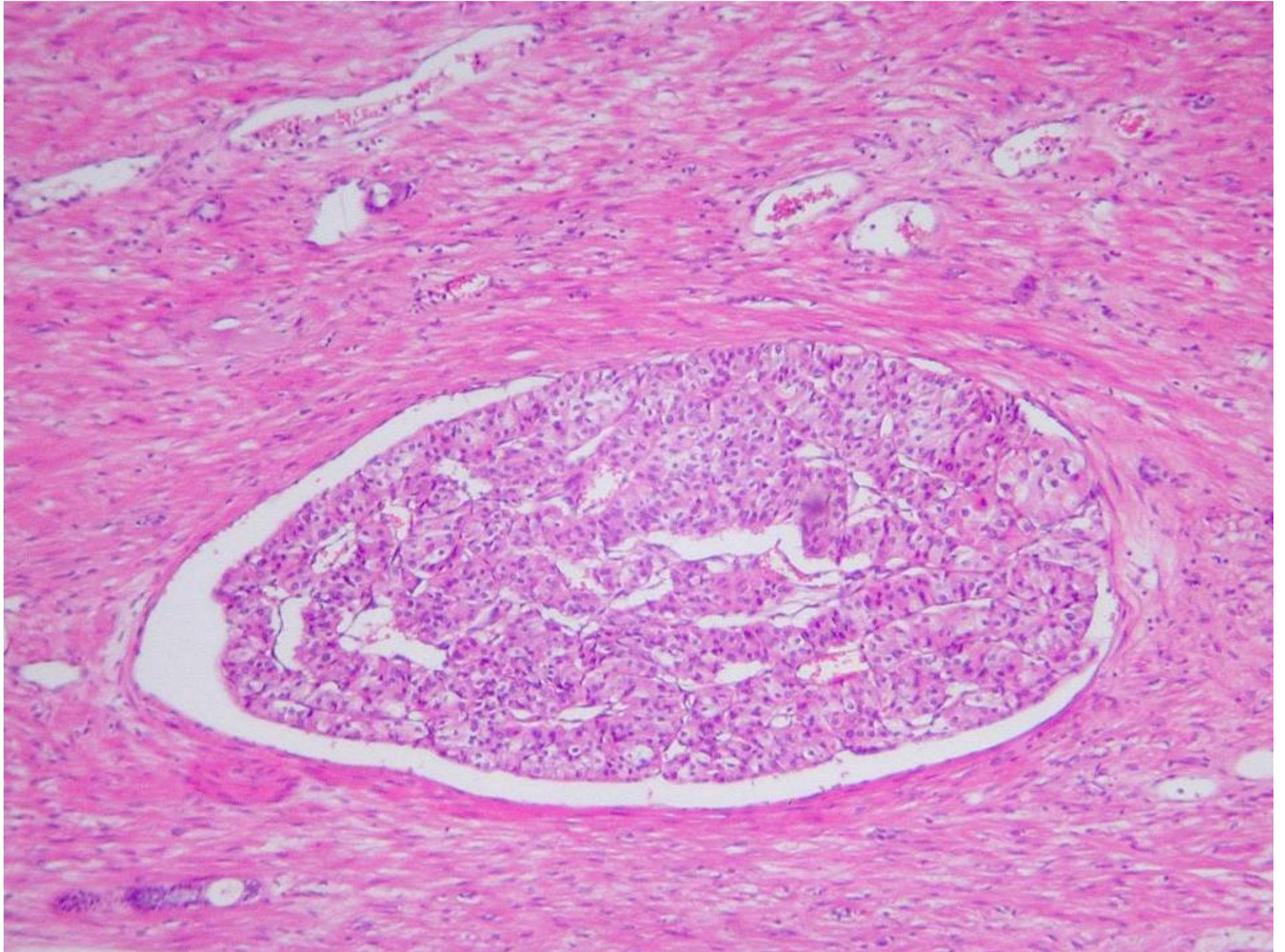

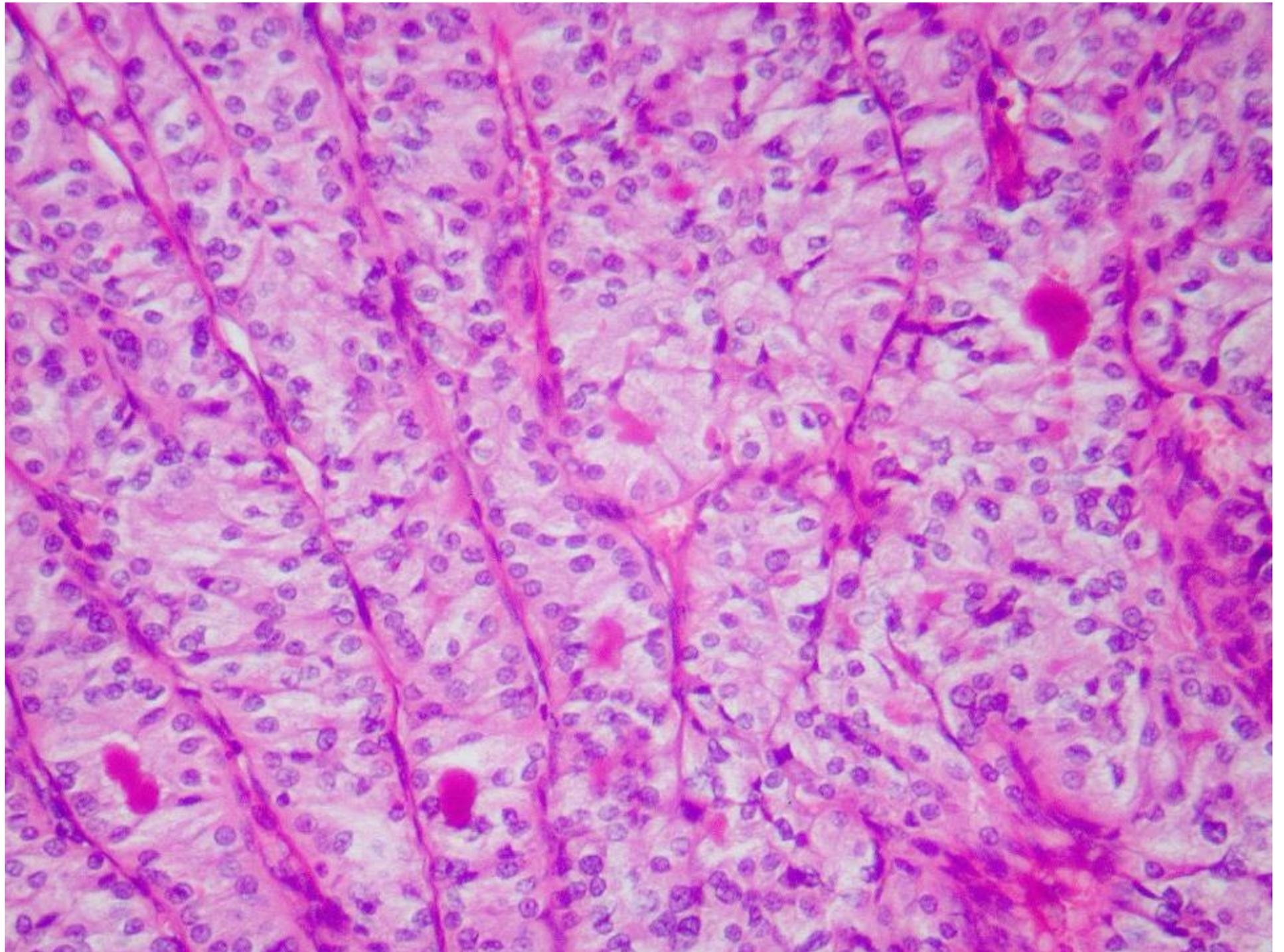

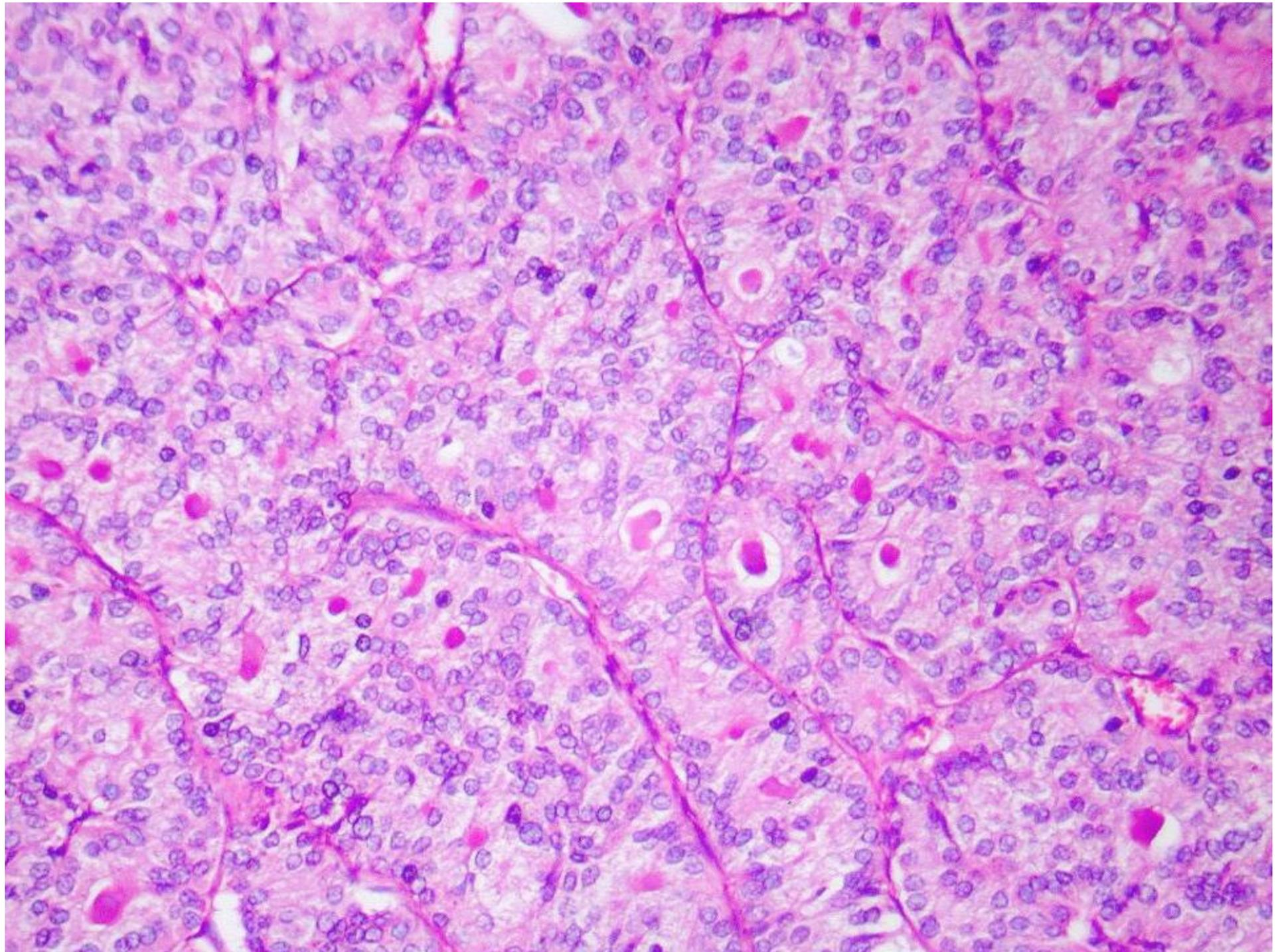

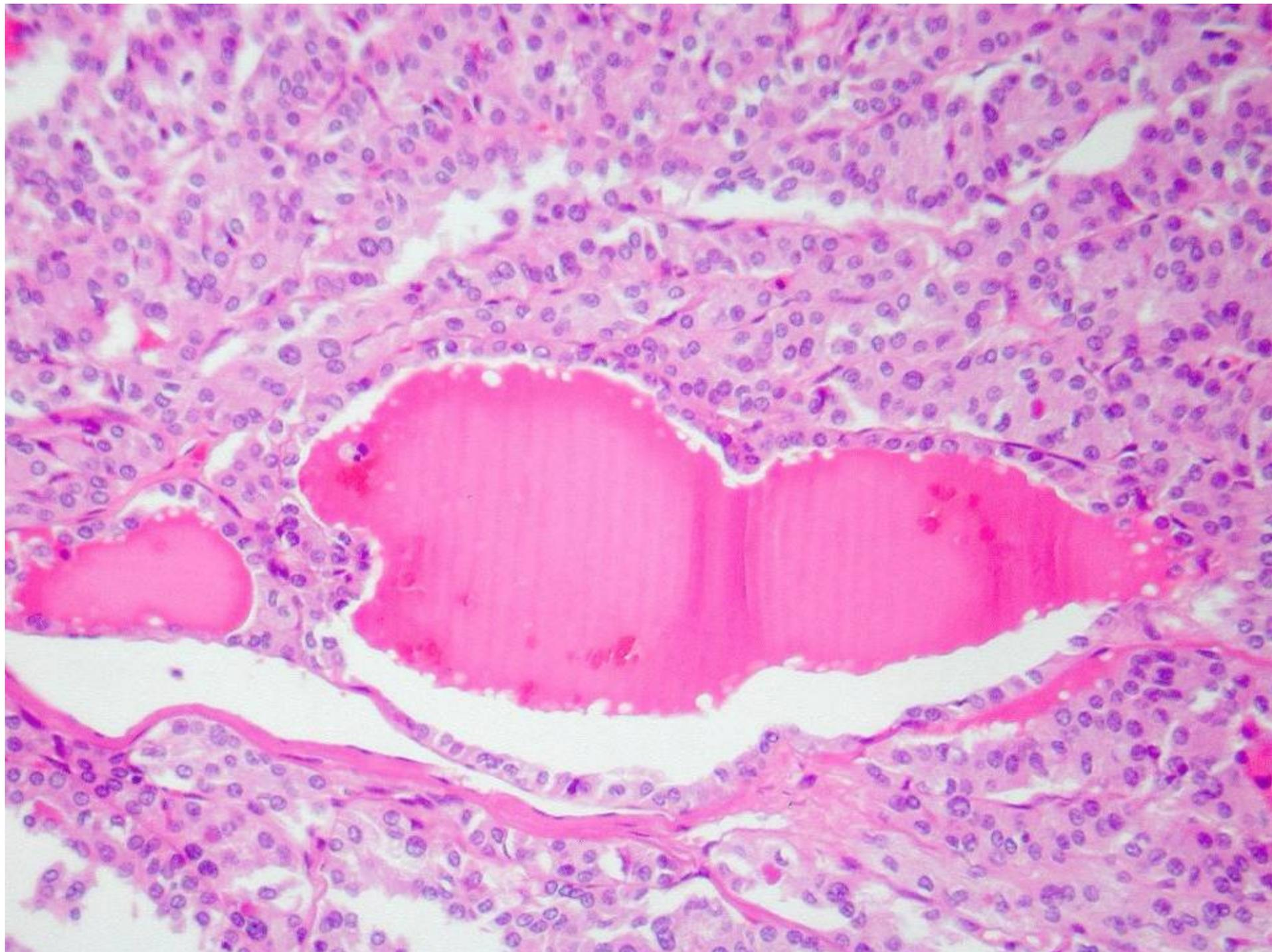

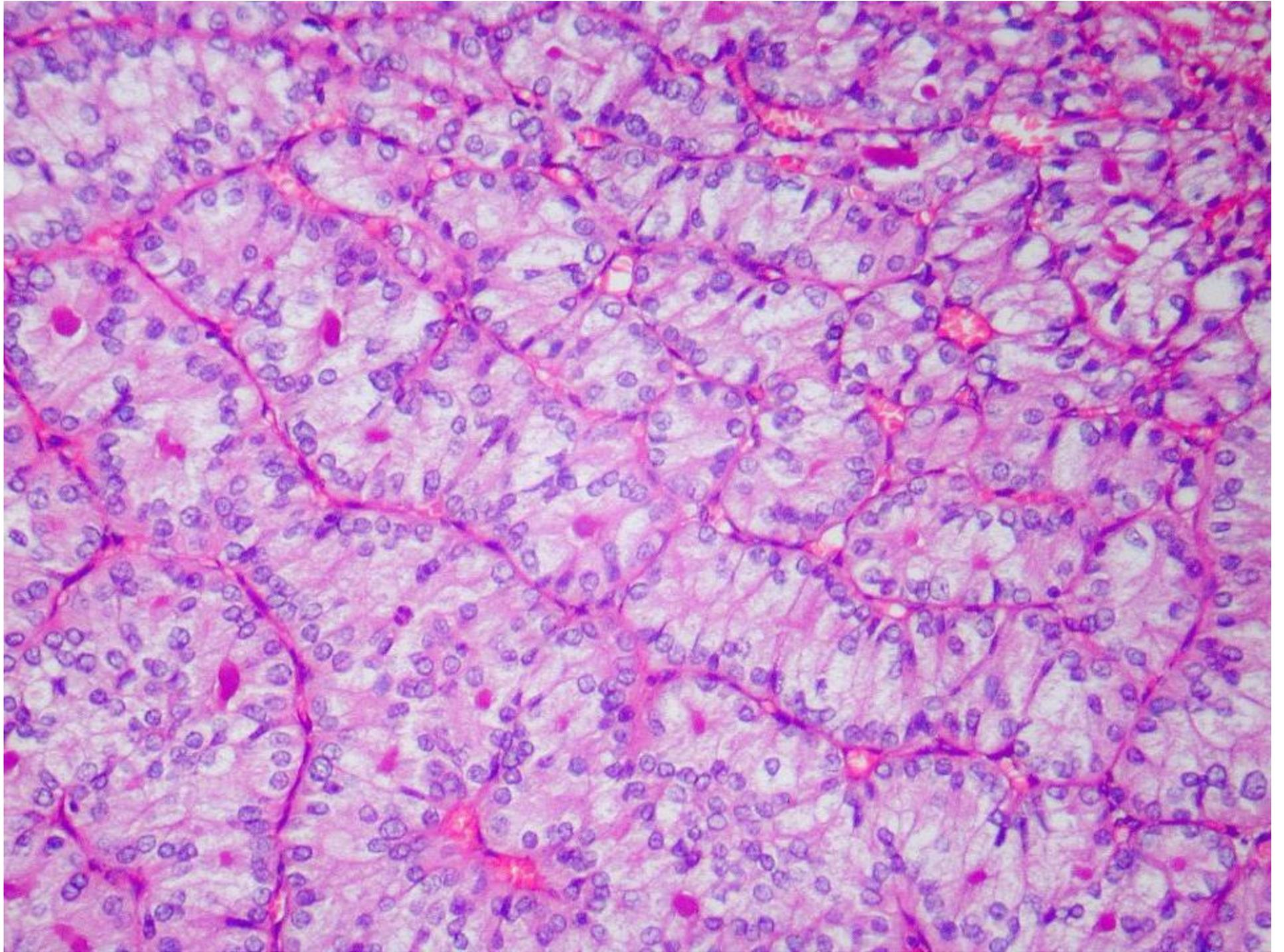

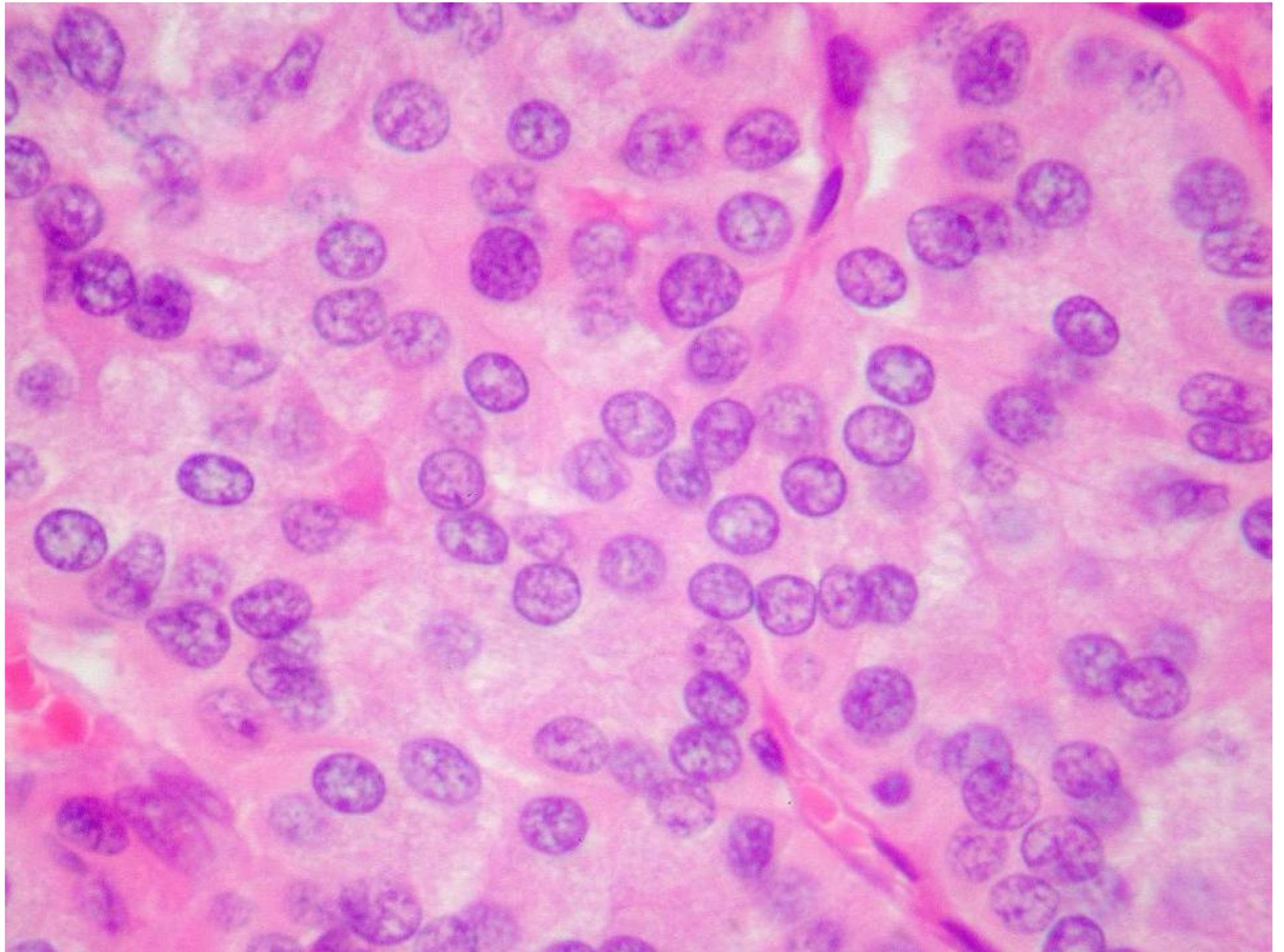

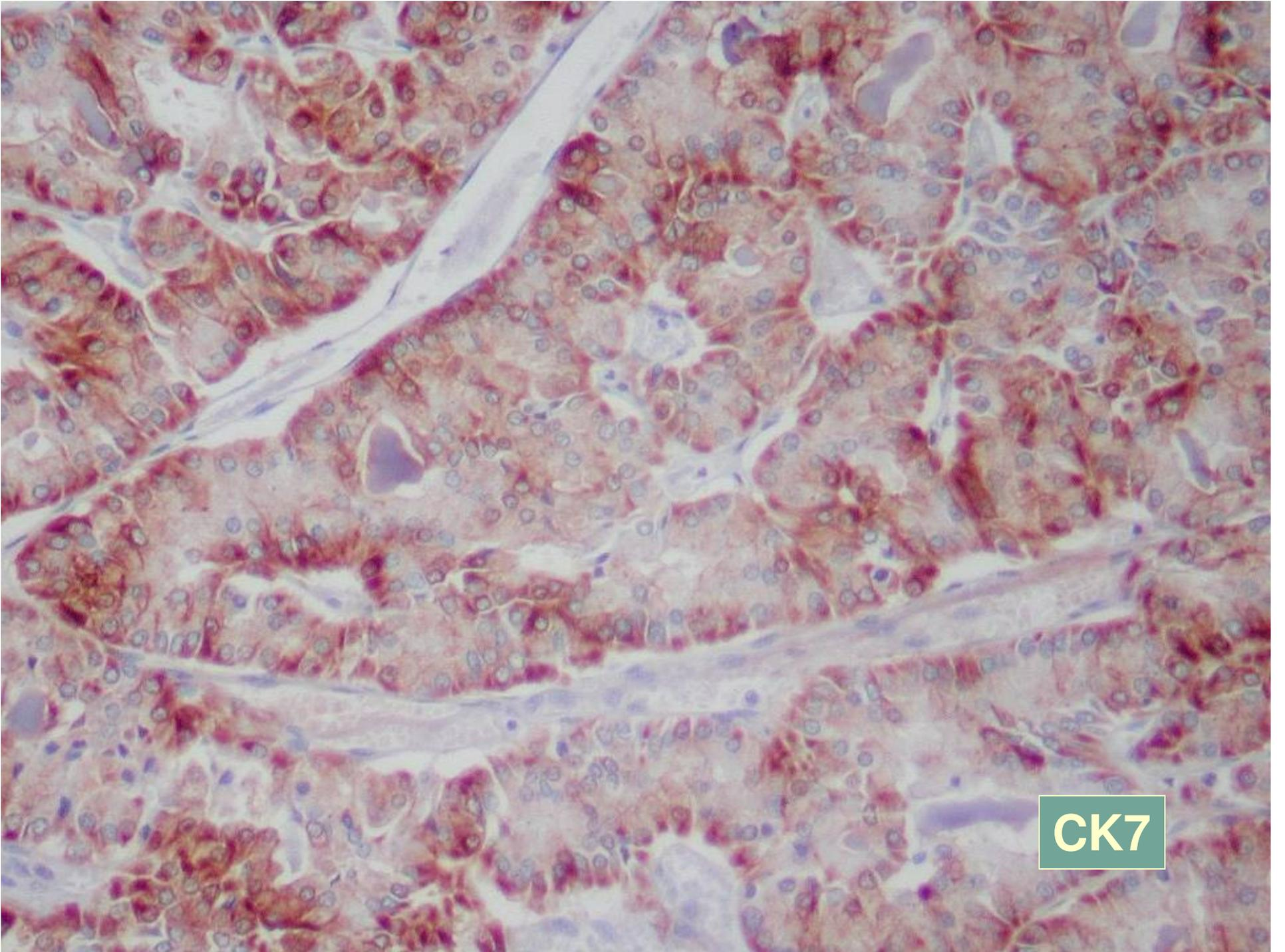

CK7



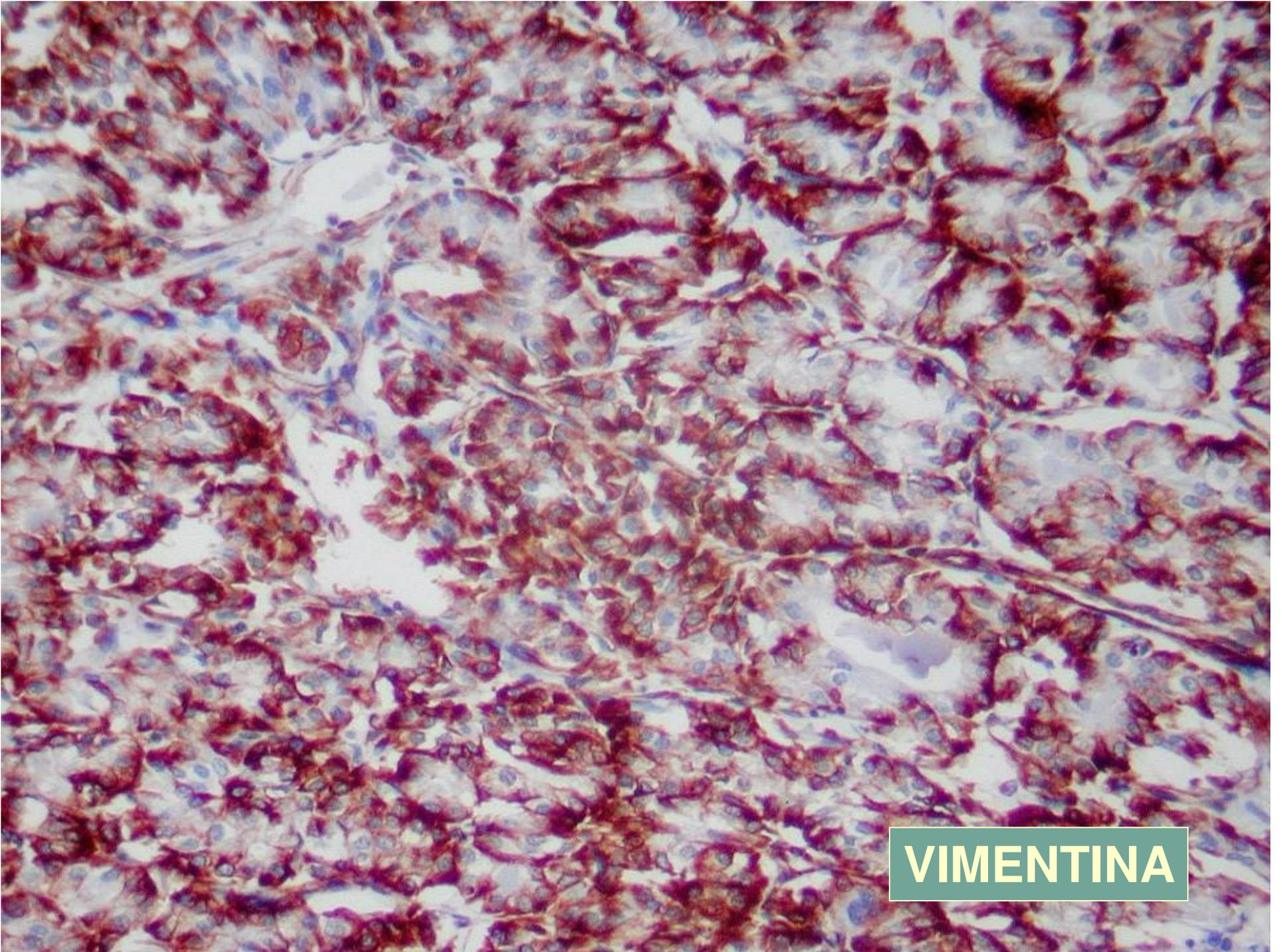

VIMENTINA



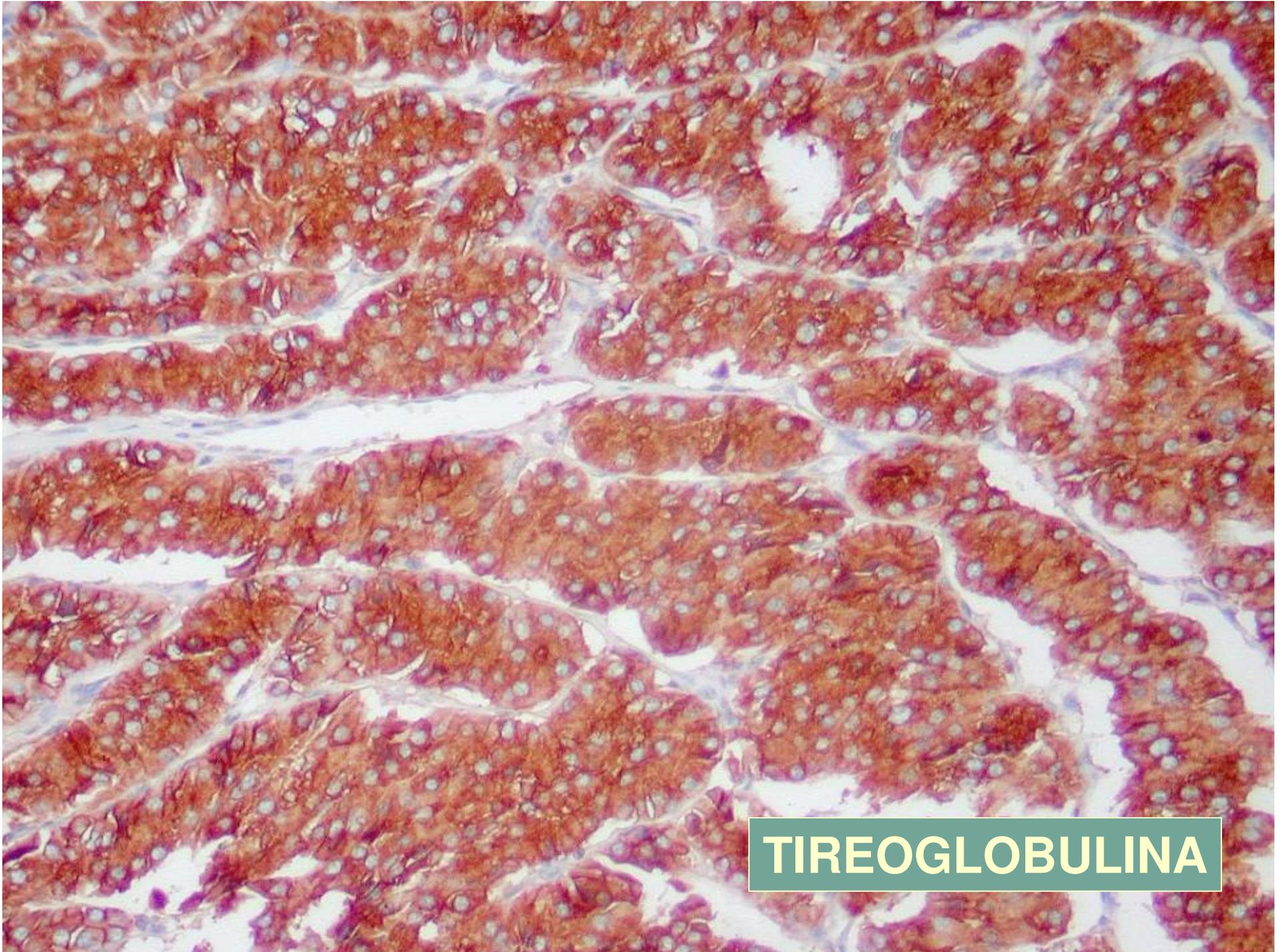

TIREOGLOBULINA



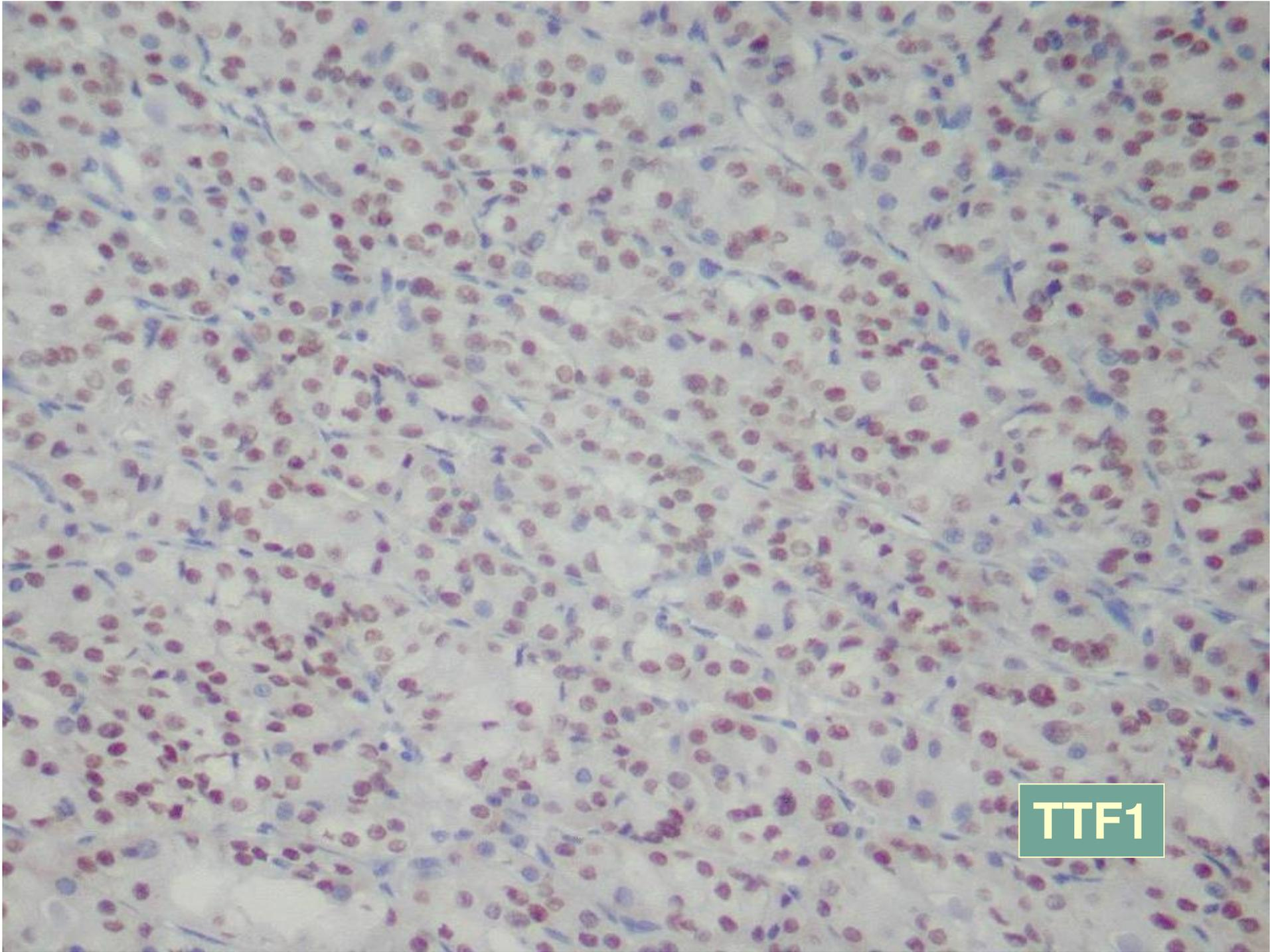

TTF1



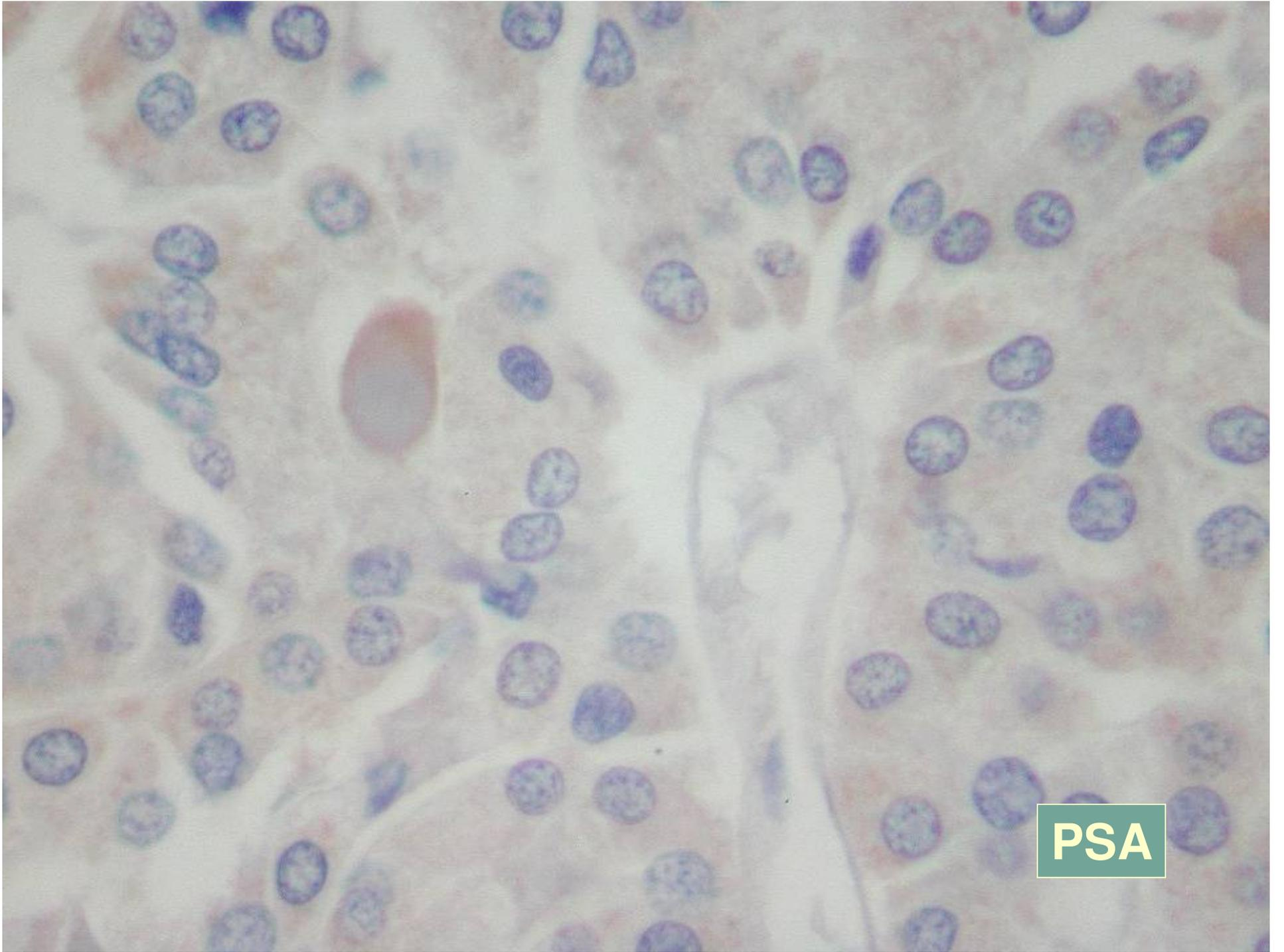

PSA



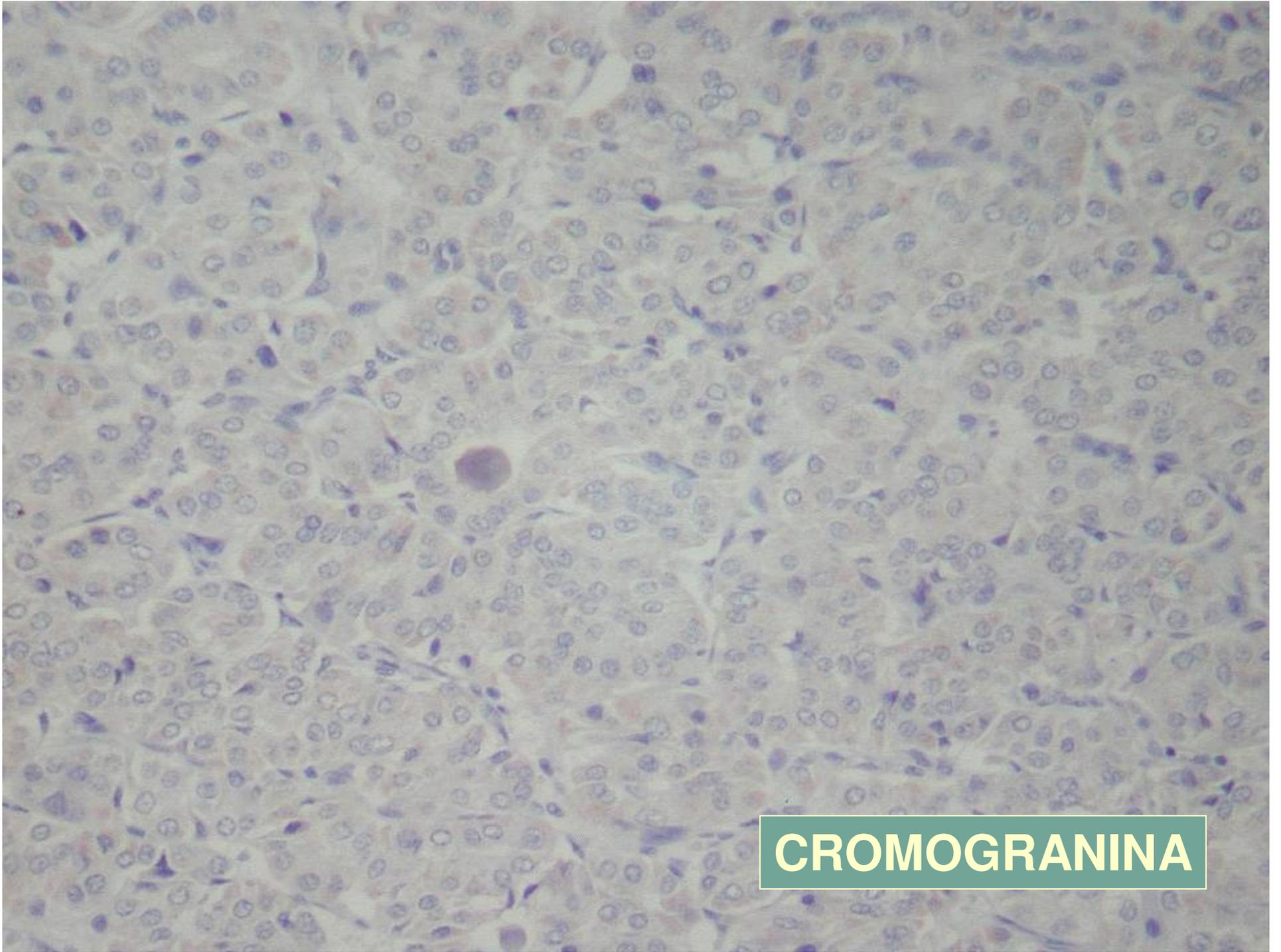

CROMOGRANINA



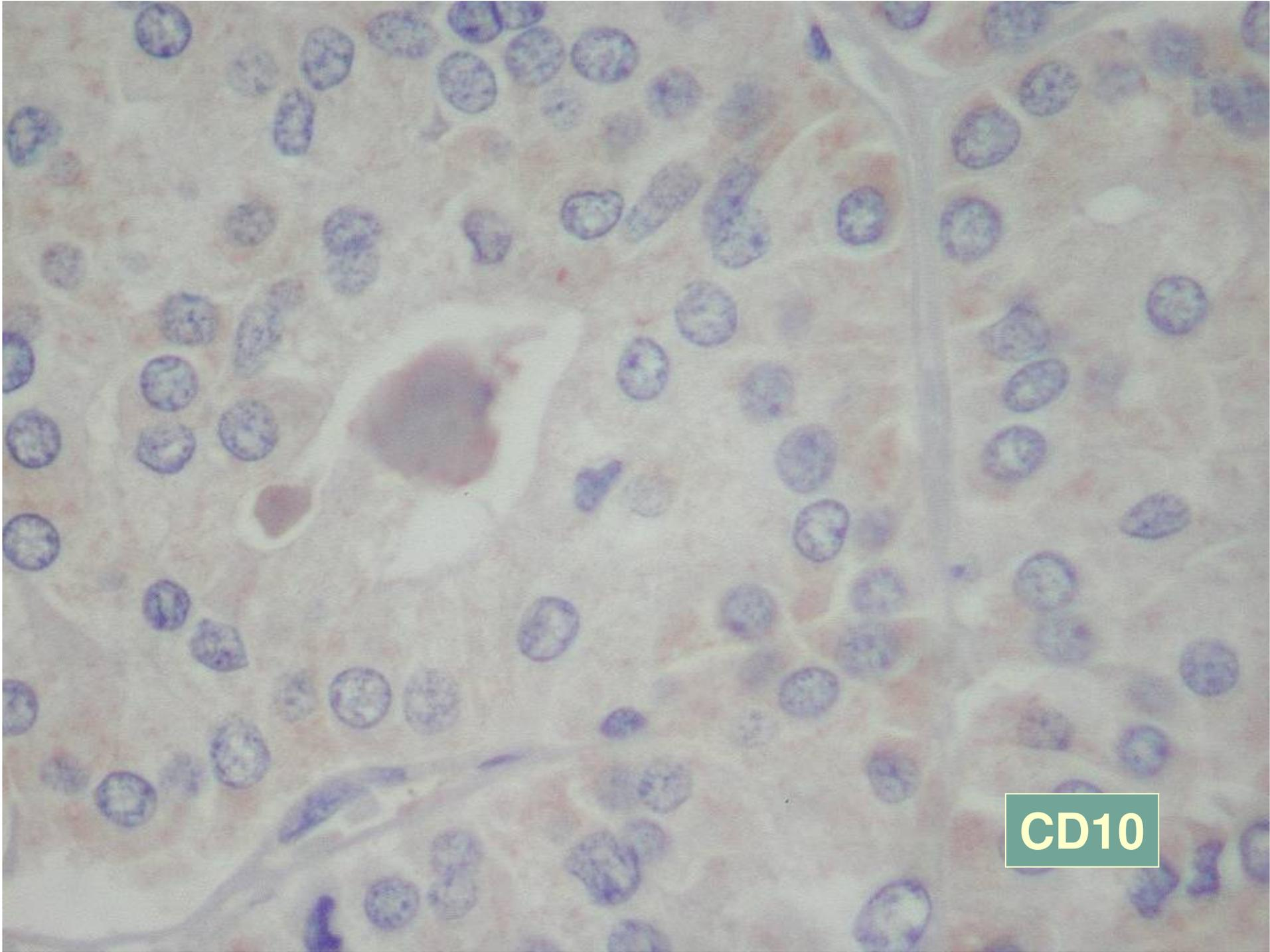

CD10



**Qual é o
diagnóstico?**



CASO DO MÊS

*Agradecemos a sua
participação*

